

Available online at www.sciencedirect.com



journal homepage: www.jfma-online.com

CASE REPORT



from an infected dentigerous cyst—A case report

Intraosseous verrucous carcinoma arising

Chih-Yu Peng^{a,b}, Yu-Feng Huang^{a,b}, Ming-Yi Lu^{a,b}, Yu-Hsien Lee^{a,b}, Chuan-Hang Yu^{a,b,*}

^a School of Dentistry, College of Oral Medicine, Chung Shan Medical University, Taichung, Taiwan, ROC

^b Department of Dentistry, Oral Medicine Center, Chung Shan Medical University Hospital, Taichung, Taiwan, ROC

Received 20 May 2012; received in revised form 10 July 2012; accepted 25 July 2012

KEYWORDS

dentigerous cyst; intraosseous verrucous carcinoma; odontogenic cyst Intraosseous verrucous carcinoma (IOVC) arising from an odontogenic cyst is extremely rare. We report a case of intraosseous verrucous carcinoma in a 74-year-old male who presented with a left mandibular swelling with recurrent pus discharge from gingiva of tooth #35. Panoramic radiography revealed an impacted tooth #34 and a large well-defined, radiolucent lesion surrounding the crown of tooth #34. The clinical diagnosis was an infected dentigerous cyst. Surgical excision of the cyst together with extraction of tooth #34 was performed. Histopathological examination showed proliferation of hyperparakeratotic stratified squamous cyst lining epithelium and down-growth of broad and bulbous epithelial ridges with pushing border invasion into the fibrous cystic wall. A verrucous carcinoma arising from an infected dentigerous cyst was diagnosed. There was no recurrence of the tumor 5 months after surgery. Copyright © 2012, Elsevier Taiwan LLC & Formosan Medical Association. All rights reserved.

Introduction

Primary intraosseous squamous cell carcinoma (PIOSCC) is a rare entity of oral cavity. It is defined as a central jaw

* Corresponding author. Department of Dentistry, Oral Medicine Center, Chung Shan Medical University Hospital, Number 110, Chien-Kuo N. Road, Section 1, Taichung 40201, Taiwan, ROC.

E-mail address: tao2008@csmu.edu.tw (C.-H. Yu).

bone carcinoma derived from odontogenic epithelia. There are three subcategories of PIOSCC: (1) a solid tumor that invades marrow spaces and induces osseous resorption, (2) squamous cancer arising from the epithelial lining of an odontogenic cyst, and (3) a squamous cell carcinoma in association with other benign epithelial odontogenic tumors.¹

The incidence of PIOSCC is estimated to be 1-2% of all oral cancers.² The most common type of PIOSCC is a well-

0929-6646/\$ - see front matter Copyright © 2012, Elsevier Taiwan LLC & Formosan Medical Association. All rights reserved. http://dx.doi.org/10.1016/j.jfma.2012.07.034 to moderately differentiated squamous cell carcinoma,² and most are arising from residual/radicular cyst.^{2,3} Primary intraosseous verrucous carcinoma (PIOVC) arising from an odontogenic cyst, which belongs to a subtype of PIOSCC, is extremely rare. Only three cases have been reported in the English literature up to date.^{4–6} In this article, we report a PIOVC arising from an infected dentigerous cyst in the left anterior and premolar region of the mandible of a 74-year-old male patient. Comparison of patients' demographic data, treatment, and prognosis with three previously reported cases are also presented and discussed.

Case report

A 74-year-old male patient complained of a swelling with mild pain at teeth #34 and #35 area for 6 months. He noticed it because of pus discharge from the lingual gingiva of tooth #35. He visited a local dental clinic, where antibiotics and analgesics were prescribed for the patient without a definite diagnosis. The symptoms subsided after medication but the swelling persisted. He ignored it until biting pain and severe mobility of tooth #35 developed 2 months ago. He did not seek treatment and took some medicines bought from a local pharmacy. Although he felt better after medication, the swelling was still present. On August 12, 2011, pus discharge recurred and increased in

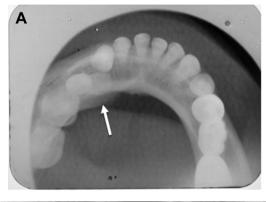

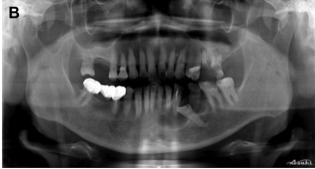

Figure 1 Radiographic images of the patient. (A) Mandibular occlusal radiograph revealing a prominent lingual cortical plate expansion from tooth #33 to #35 (arrow). (B) Panoramic radiograph demonstrating an impacted tooth #34 and a large well-defined, radiolucent lesion surrounding the crown of tooth #34. The radiolucent lesion measured approximately 3.5×1.9 cm in diameter and extended from the periapical area of tooth #31 to the mesial aspect of tooth #36.

amount than that of the previous episode. He visited the Department of Dentistry, Oral Medicine Center, Chung Shan Medical University Hospital and asked for treatment.

Extraoral examination showed no significant facial asymmetry or cervical lymphadenopathy. Intraoral examination revealed a swelling at the lingual side of the left lower canine and premolar area. Mobility grade II (tooth mobility more than 1 mm) of tooth #35 was noted. The mandibular occlusal radiograph revealed a prominent lingual cortical plate expansion from tooth #33 to #35 (Fig. 1A). Panoramic radiography demonstrated an impacted tooth #34 with a large well-defined, radiolucent lesion surrounding the crown of tooth #34. The radiolucent lesion extended from the periapical area of tooth #31 to the mesial aspect of tooth #36 (Fig. 1B). It measured approximately 3.5 \times 1.9 cm in diameter. Under the clinical impression of an infected dentigerous cyst, operation was suggested but delayed because the patient had hypertension and cardiovascular disease that was currently treated

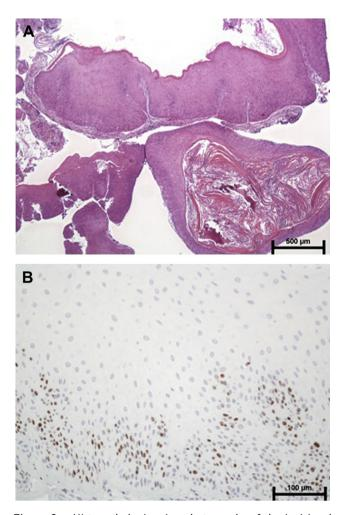

Figure 2 Histopathologic microphotographs of the incisional biopsy specimen. (A) Low-power view showing hyperparakeratotic and acanthotic stratified squamous cyst lining epithelium. Epithelial dysplasia with broad rete ridges was also seen (H&E, original magnification, $40 \times$). (B) Immunohistochemical staining of Ki-67 demonstrating numerous positive nuclear staining at the lower one-third layer of the lining epithelium (original magnification, $200 \times$).

with aspirin. He was arranged for extraction of tooth #35 on August 19, 2011. Incisional biopsy of the cyst wall was performed, and the histopathological diagnosis was "an odontogenic cyst with dysplasia of the lining epithelium" (Fig. 2A). Immunohistochemical staining of Ki-67 demonstrated numerous positive nuclear staining at the lower one-third layer of the lining epithelium, suggestive of a relatively high proliferation activity of the lining epithelial cells (Fig. 2B). Root canal therapy for tooth #33 was finished on September 16, 2011, and the patient was admitted for surgical excision of the cyst on October 13, 2011.

The patient's medical history included a colon cancer which was treated by surgery 39 years ago, a duodenal ulcer-induced peritonitis that was treated with surgery 6 years ago, and an abdominal fistula which was treated with surgery 3 years ago. Recently, he had hypertension and diabetes mellitus that were well controlled by medication. The patient had an areca quid chewing habit for 15 years, but had quit the habit 12 years ago. He also had been smoking cigarettes for 50 years.

Routine blood and chest X-ray examinations showed no abnormal findings. After general anesthesia, the cystic lesion together with the impacted tooth #34 was surgically removed. The specimen was subsequently sent for histopathological examination. Grossly, the surgical specimen exhibited a cystic lesion that was attached to the cervical area of the crown of an impacted tooth #34. On cutting, the inner surface of the cyst revealed prominent grayish-white verrucous projections (Fig. 3). Microscopically, it showed proliferation of hyperparakeratotic stratified squamous cyst lining epithelium and down-growth of broad and bulbous epithelial ridges with pushing-border invasion into

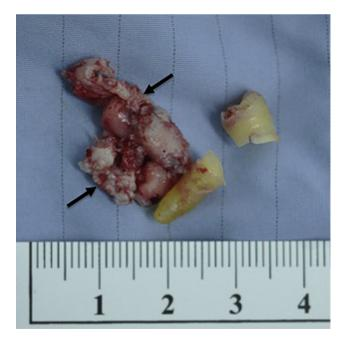

Figure 3 Gross photograph of the surgical specimen exhibiting a cystic lesion attached to the cervical area of the crown of an impacted tooth #34. On cutting, the inner surface of the cyst revealed prominent grayish-white verrucous projections (arrows).

the fibrous cystic wall. There was also a moderate chronic inflammatory cell infiltrate in the fibrous cystic wall. Transition of an odontogenic lining epithelium to a verrucous hyperplastic epithelium could be seen (Fig. 4A). Mild dysplasia, focal dyskeratosis, and atypical squamous cells with prominent nuclear and cellular pleomorphism were present. Increased mitotic figures in the basal and parabasal epithelial cells were also seen (Fig. 4B). A verrucous carcinoma (VC) arising from an infected dentigerous cyst was diagnosed. The clinical stage of the VC was stage IV because of bone involvement.⁷

The patient had an uneventful recovery after surgery. Post-operation computed tomography scan and whole-body fluorodeoxyglucose positron emission tomography scan

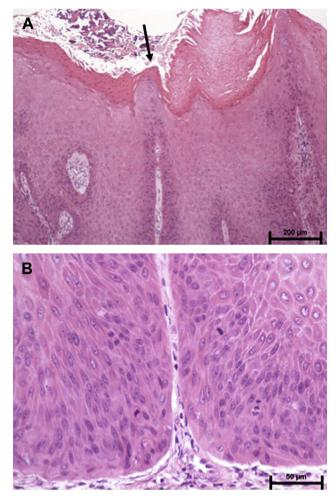

Figure 4 Histopathologic microphotographs of the surgical specimen. (A) Low-power view showing proliferation of hyperparakeratotic stratified squamous cyst lining epithelium and down-growth of broad and bulbous epithelial ridges with pushing-border invasion into the fibrous cystic wall. There was a moderate chronic inflammatory cell infiltrate in the fibrous cystic wall as well. Transition of an odontogenic lining epithelium (left to the arrow) to a verrucous hyperplastic epithelium (right to the arrow) could be seen (H&E, original magnification, $100 \times$). (B) High-power view showing nuclear and cellular pleomorphism and increased mitotic figures in the basal and parabasal epithelial cells (H&E, original magnification, $400 \times$).

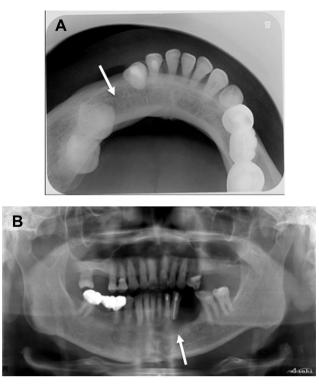

Figure 5 (A) Mandibular occlusal and (B) panoramic radiographs taken 5 months after surgery, showing a well-healed surgical bone defect (arrows).

were taken 2 months after surgery. Positron emission tomography image showed no residual tumor and regional or distant metastasis of the tumor. The computed tomography image was also unremarkable. Mandibular occlusal and panoramic radiographies showed a well-healed surgical bone defect and no recurrence of the tumor 5 months after surgery (Fig. 5A and B).

Discussion

PIOVC arising from an odontogenic cyst is extremely rare. Bodner et al² reviewed the literature from 1938 to 2010 and found only three cases of PIOVC arising from an odontogenic cyst. Data on age, sex, size, location, and symptoms and signs of the three reported cases and the present case are listed in Table 1. The age of the three patients ranged from 56 to 74 years, while in one patient the age was not given. There were three male and one female patients, and both jaws were equally affected. Clinically, PIOVC was reported as a swelling or a mass with or without abscesses. The size of the lesion varied from 2.0 to 3.5 cm in greatest diameter.

The definite diagnosis of PIOSCC may sometimes be difficult. Suei et al⁸ proposed three criteria for the diagnosis of PIOSCC: (1) it should be distinguished from SCC of the surface oral epithelium; (2) it should be ruled out as another odontogenic carcinoma; and (3) it is not a metastatic tumor from distant primary site. Woolgar et al⁷ suggested a useful criterion in which a transition between the normal cyst lining epithelium and the SCC may be present in histologic sections. Our present case fulfilled both of their criteria and would be the fourth of such a case.

The pathogenesis of PIOSCC is still unknown. The mechanisms of malignant transformation of lining epithelium in odontogenic cysts are not clear. It is still controversial that long-standing chronic inflammation appears to be a predisposing factor for malignant transformation of the cyst lining epithelium.^{3,7,9} Molecular investigations revealed that genetic alterations may be involved in part of the pathogenesis.¹⁰

VC is a low-grade variant of squamous cell carcinoma (SCC)¹¹ that may arise from potentially malignant disorders, such as oral leukoplakia, oral erythroleukoplakia, or oral verrucous hyperplasia.¹² There is a significant correlation between areca guid chewing and the development of SCC and leukoplakia.¹³⁻¹⁶ The main etiologies that cause oral SCC in Taiwan are areca quid chewing, cigarette smoking, and alcohol consumption. There are 2 million people who habitually chew areca quids¹⁷; approximately 80% of all oral cancer deaths are associated with this habit.¹⁸ Of the three previously reported cases, only one patient presented by Enriquez et al⁴ had a long history of cigarette smoking. In our case, the patient had an areca quid chewing habit for 15 years but had quit the habit 12 years ago. He also smoked for 50 years. Further studies are needed to elucidate whether the areca guid or tobacco carcinogens in the bloodstream may circulate to the chronic inflammatory site to induce a PIOSCC or a PIOVC.

The treatment, follow-up period, and prognosis of the four PIOVC cases are shown in Table 2. The treatment of choice for a VC is surgical excision without radical neck dissection because metastasis of VC is extremely rare.¹¹ In three of the four cases, surgical excision was the treatment modality, whereas one patient received enucleation of the lesion. All patients did not accept any form of neck dissection. There is no recurrence or metastasis of tumor observed in the follow-up period ranging from 5 to 48 months.

Table 1 Age, sex, size, location, and symptoms and signs of the four patients with an intraosseous verrucous carcinoma arising from an odontogenic cyst.

| Authors (year of publication) | Age (y) | Sex | Size (mm) | Location | Symptoms and signs |
|---|-------------------|----------------|--------------------------|--------------------------------|---|
| Enriquez et al (1980) Pomatto et al (2001) | 56 Young woman | Male Female | $\frac{20 \times 20}{a}$ | Right mandible Left maxilla | A draining mass Recurrent abscesses |
| Mohtasham et al (2008) | 58 | Male | 35 	imes 25 | Right maxilla | Exophytic polypoid mass |
| Peng et al | 74 | Male | 35 × 19 | Left mandible | Swelling and recurrent pus discharge |

^a From tooth #26 to the posterior wall of the maxillary tuberosity.

| Authors (year of publication) | Treatment | Follow-up period (mo) | Prognosis |
|-------------------------------|---|-----------------------|-----------------------------|
| Enriquez et al (1980) | Surgical excision (<i>en</i> bloc resection) | 48 | No recurrence or metastasis |
| Pomatto et al (2001) | Surgical excision | 8 | No recurrence or metastasis |
| Mohtasham et al (2008) | Enucleation | 20 | No recurrence or metastasis |
| Peng et al | Surgical excision | 5 | No recurrence or metastasis |

Table 2 Treatment, follow-up period and prognosis of the four patients with an intraosseous verrucous carcinoma arising from an odontogenic cyst.

We reported a case of PIOVC arising from an infected dentigerous cyst in a 74-year-old male patient. The tumor was treated by surgical excision. After a 5-month follow-up, radiographic images showed a well-healed surgical bone defect. No recurrence or metastasis of the tumor was found. Although the pathogenesis of PIOSCC or PIOVC is still unknown, we suggest that it may arise from the lining epithelium of an odontogenic cyst after long-term stimulation from a chronic inflammatory process induced by repeated infections. Because of the excellent prognosis of VC following surgical resection, it is mandatory to correlate the clinical and histopathological findings when establishing a diagnosis.

References

- 1. Eversole LR, Siar CH, van der Waal I. Primary intraosseous squamous cell carcinomas. In: Barnes L, Evson JW, Reichart P, Sidransky D, editors. *World Health Organization classification of tumors. Pathology and genetics head and neck tumors.* Lyon: IARC Press; 2005. p. 290.
- Bodner L, Manor E, Shear M, van der Waal I. Primary intraosseous squamous cell carcinoma arising in an odontogenic cyst – a clinicopathologic analysis of 116 reported cases. J Oral Pathol Med 2011;40:733–8.
- Schwimmer AM, Aydin F, Morrison SN. Squamous cell carcinoma arising in residual odontogenic cyst. Report of a case and review of literature. Oral Surg Oral Med Oral Pathol 1991;72:218–21.
- Enriquez RE, Ciola B, Bahn SL. Verrucous carcinoma arising in an odontogenic cyst. Report of a case. Oral Surg Oral Med Oral Pathol 1980;49:151–6.
- Pomatto E, Carbone V, Giangrandi D, Falco V. Primary intraosseous verrucous carcinoma developing from a maxillary odontogenic cyst: case report. *Tumori* 2001;87:444–6.
- Mohtasham N, Babazadeh F, Jafarzadeh H. Intraosseous verrucous carcinoma originating from an odontogenic cyst: a case report. J Oral Sci 2008;50:91–4.

- 7. Woolgar JA, Triantafyllou A, Ferlito A, Devaney KO, Lewis JS, Rinaldo A, et al. Intraosseous carcinoma of the jaws: a clinicopathologic review: Part III. Primary intraosseous squamous cell carcinoma. *Head Neck* DOI 10.1002/hed.22922.
- Suei Y, Tanimoto K, Taguchi A, Wada T. Primary intraosseous carcinoma: review of the literature and diagnostic criteria. *J Oral Maxillofac Surg* 1994;52:580–3.
- 9. Gardner AF. The odontogenic cyst as a potential carcinoma: a clinico-pathologic appraisal. J Am Dent Assoc 1969;78: 746-55.
- Alevizos I, Blaeser B, Gallagher G, Ohyama H, Wang DT, Todd R. Odontogenic carcinoma: a functional genomic comparison with oral mucosal cell carcinoma. *Oral Oncol* 2002;38:504-7.
- Neville BW, Damm DD, Allen CM, Bouquot JE. Oral and maxillofacial pathology. Philadelphia, PA: WB Saunders; 2009. p. 422–423.
- **12.** Chen HM, Yu CH, Tu PC, Yeh CY, Tsai T, Chiang CP. Successful treatment of oral verrucous hyperplasia and oral leukoplakia with topical 5-aminolevulinic acid-mediated photodynamic therapy. *Lasers Surg Med* 2005;**37**:114–22.
- 13. Thomas S, Kearsley J. Betel quid and oral cancer: a review. *Eur J Cancer B Oral Oncol* 1993;29B:251–5.
- Ko YC, Huang YL, Lee CH. Betel quid chewing, cigarette smoking and alcohol consumption related to oral cancer in Taiwan. J Oral Pathol Med 1995;24:450–3.
- **15.** Zain RB, Gupta PC, Warnakulasuriya S, Shrestha P, Ikeda N, Axell T. Oral lesions associated with betel quid and tobacco chewing habits. *Oral Dis* 1997;3:204–5.
- **16.** Warnakulasuriya S, Trivedy C, Peters TJ. Areca nut use: an independent risk factor for oral cancer. *Br Med J* 2002;**324**: 799–800.
- Ko YC, Chiang TA, Chang SJ, Hsieh SF. Prevalence of betel quid chewing habit in Taiwan and related sociodemographic factors. *J Oral Pathol Med* 1992;21:261-4.
- Kwan HW. A statistical study on oral carcinomas in Taiwan with emphasis on the relationship with betel nut chewing: a preliminary report. *Taiwan Yi Xue Hui Za Zhi* 1976;75:497–505.